

A photograph of a dense forest with tall, thin trees. Sunlight filters through the canopy, creating a misty or ethereal atmosphere. The text "ACS in Remote Areas" is overlaid in white, bold font in the center of the image.

ACS in Remote Areas

Your Name, title

Organization (include logo if you have one)

“Piece of the puzzle”

- Our role is:
- Our key challenges are:



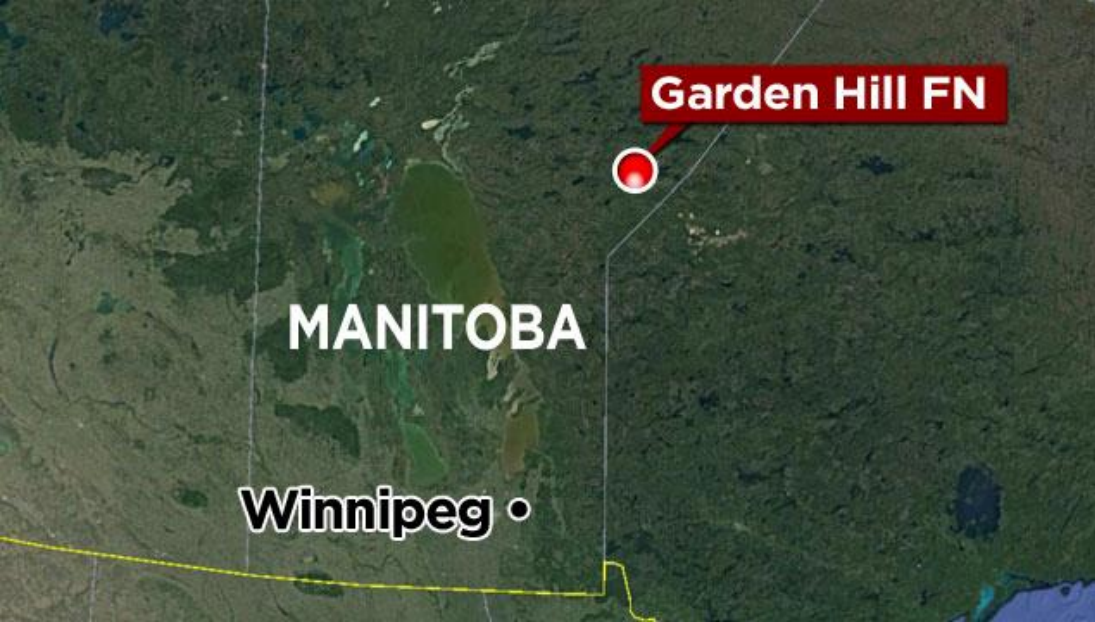

Case 1

Garden Hill:

54 M DM2, HBP, Smoker

Chest pain for 2 hours

ECG new ST depression I aVL





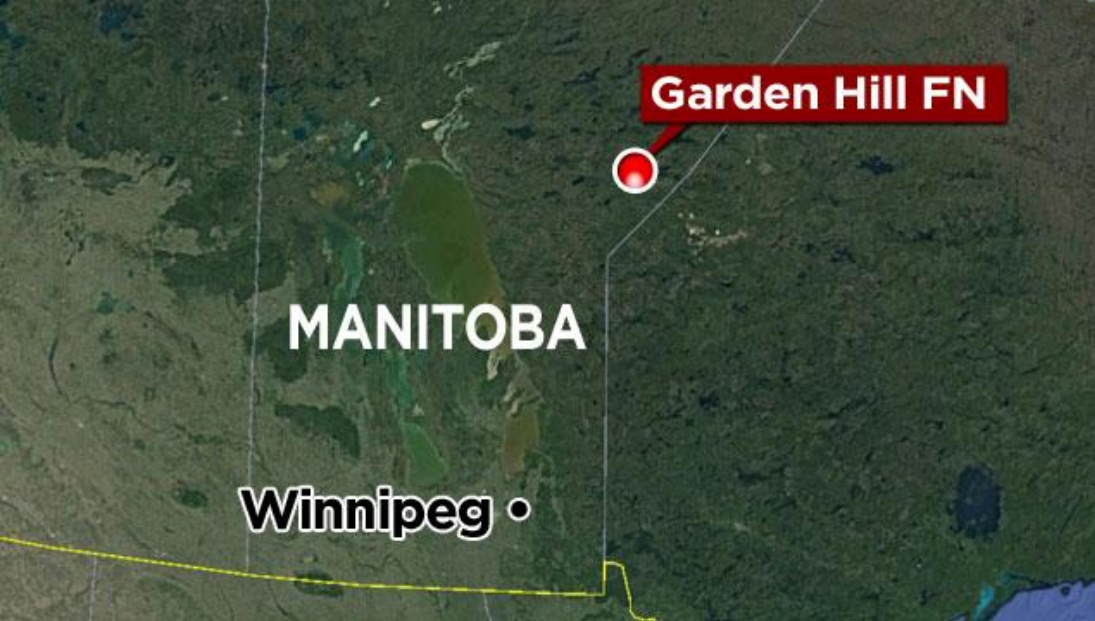

Case 1

Garden Hill:

Tnt testing?

Ecg interpretation

Advice from Cardiology

Medications Available

Transport Issues





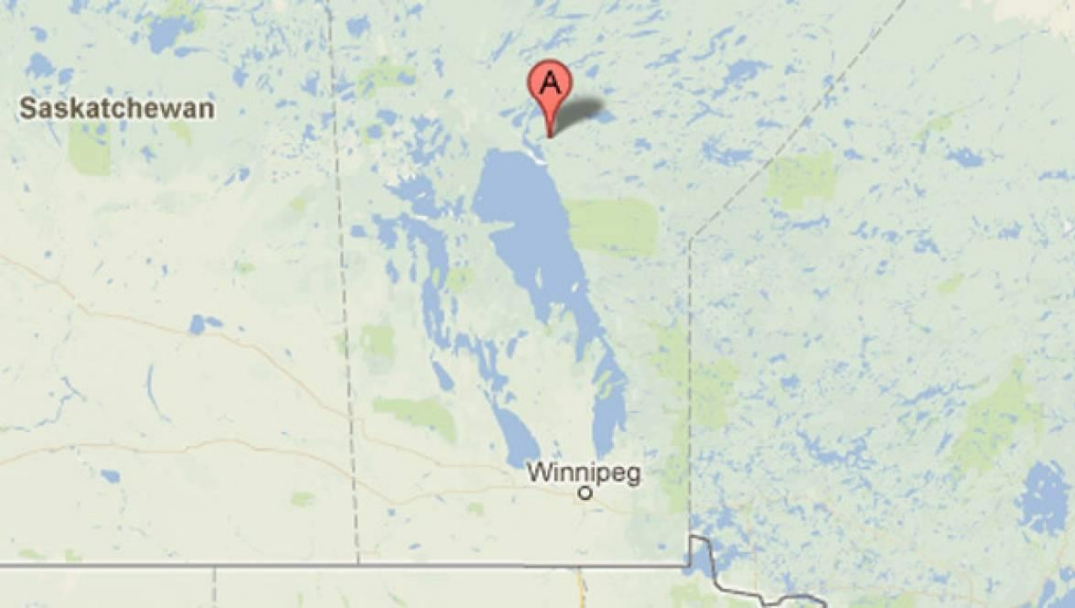

Case 2

Norway House:

60 M HBP, Smoker

Chest pain for 30 minutes

ECG new ST elevation V1-6

BP 160/100, HR 90





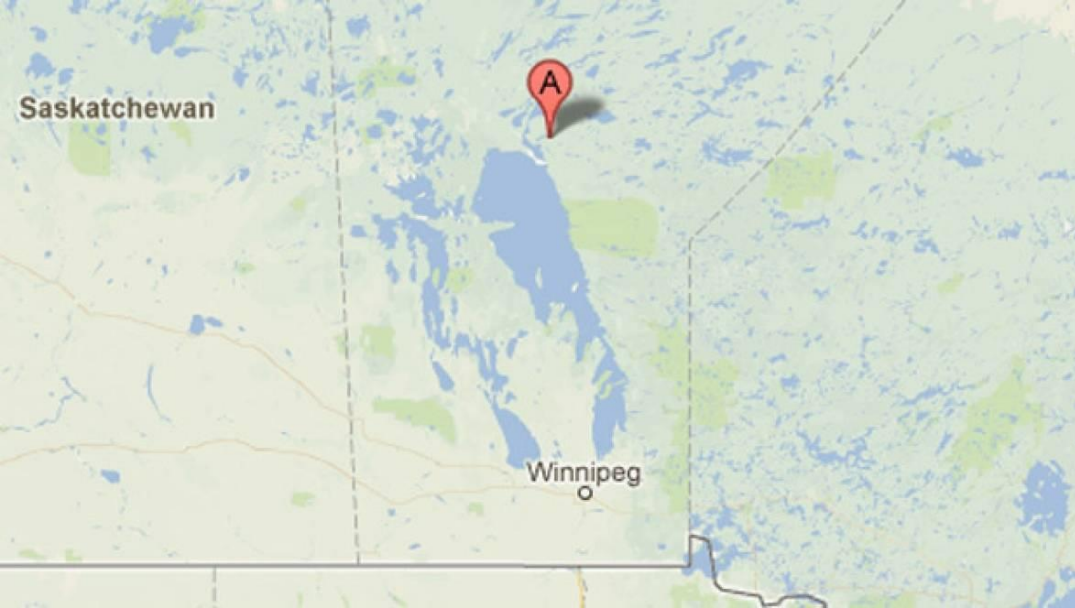

Case 2

Norway House:

Tnt testing?

Ecg interpretation

Advice from Cardiology

Medications Available

Transport Issues





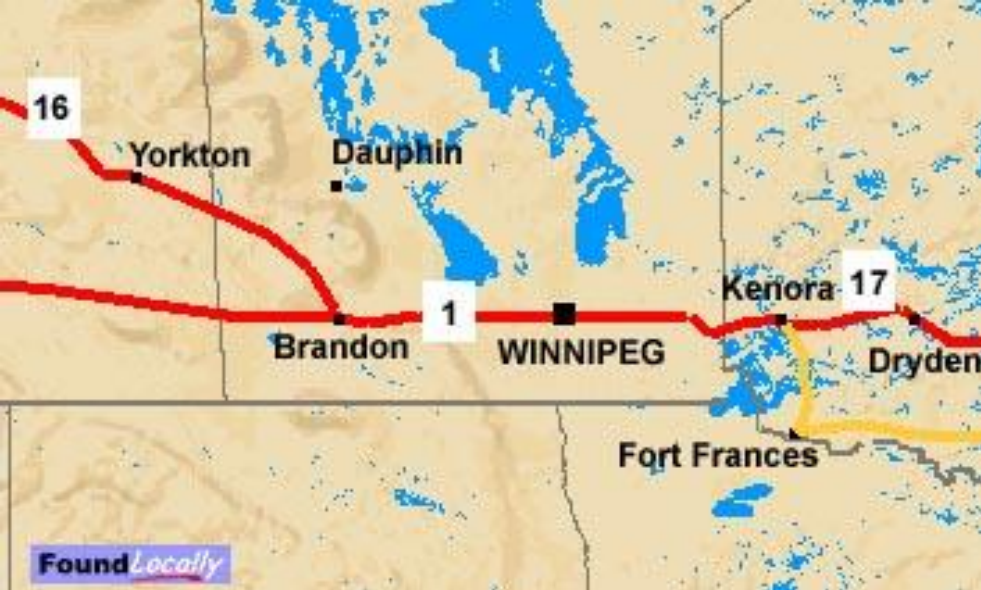

Case 3

Brandon Hospital:

48 M Smoker

Chest pain for 4 hours

ECG new ST elevation V1-6

BP 80/60, HR 120





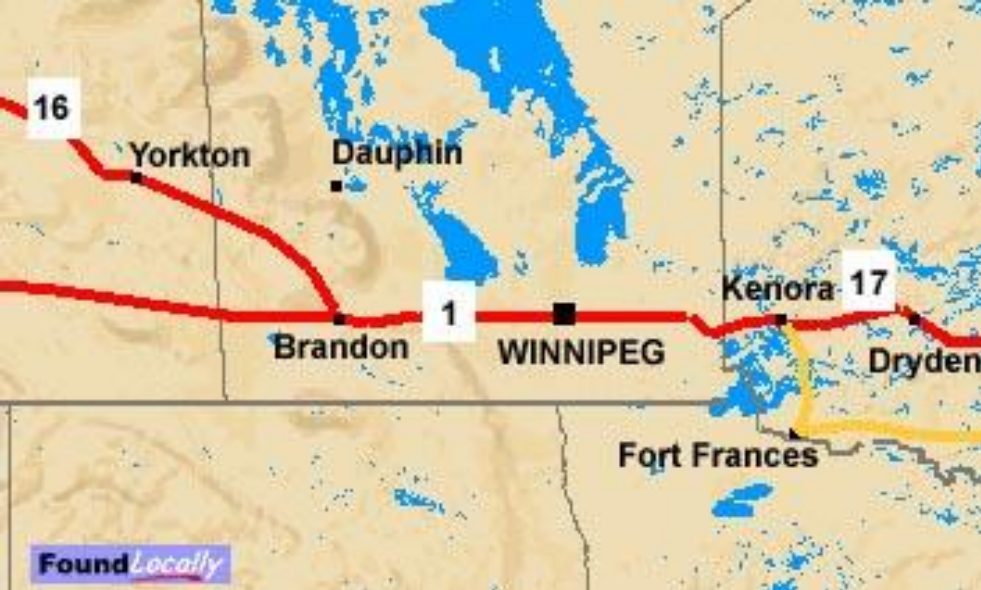

Case 3

Brandon Hospital:

Initial Management

Advice from Cardiology

Medications Available

Transport Issues





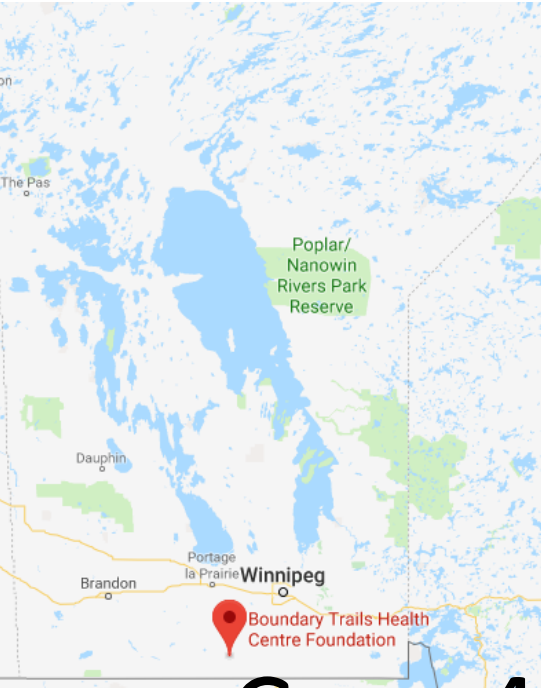

Case 4

BTHC:

72 F Dm2, CKD Cr 140,
Chest pain for 24 hours
ECG new ST depression 2, 3
BP 170/100, HR 100
Pulm Edema





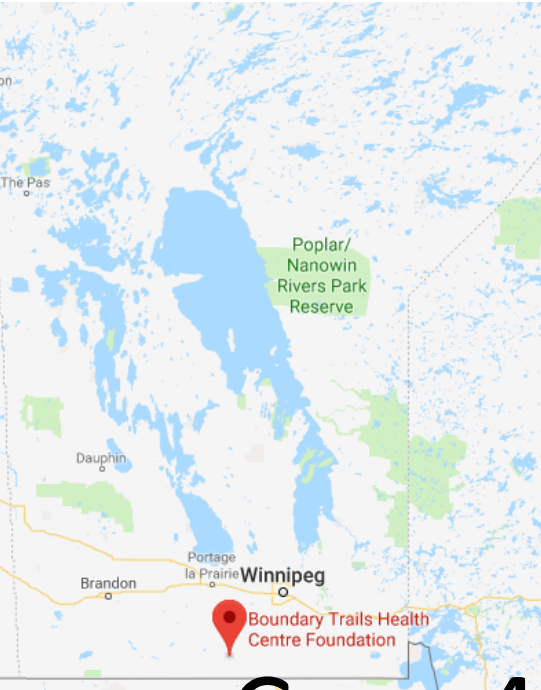

Case 4

BTHC:

Initial Management
Advice from Cardiology
Medications Available
Transport Issues

